

## Images in clinical medicine



# Clofazimine-induced skin pigmentation

 Ashwin Karnan,  Anjana Ledwani

**Corresponding author:** Ashwin Karnan, Department of Respiratory Medicine, Jawaharlal Nehru Medical College, Datta Meghe Institute of Higher Education and Research, Sawangi (Meghe), Wardha, Maharashtra, India. ashwin2700@gmail.com

**Received:** 26 Dec 2023 - **Accepted:** 17 Jan 2024 - **Published:** 26 Feb 2024

**Keywords:** Clofazimine, cough, tuberculosis, hyperpigmentation

**Copyright:** Ashwin Karnan et al. Pan African Medical Journal (ISSN: 1937-8688). This is an Open Access article distributed under the terms of the Creative Commons Attribution International 4.0 License (<https://creativecommons.org/licenses/by/4.0/>), which permits unrestricted use, distribution, and reproduction in any medium, provided the original work is properly cited.

**Cite this article:** Ashwin Karnan et al. Clofazimine-induced skin pigmentation. Pan African Medical Journal. 2024;47(86). 10.11604/pamj.2024.47.86.42513

**Available online at:** <https://www.panafrican-med-journal.com//content/article/47/86/full>

## Clofazimine-induced skin pigmentation

Ashwin Karnan<sup>1,&</sup>, Anjana Ledwani<sup>1</sup>

<sup>1</sup>Department of Respiratory Medicine, Jawaharlal Nehru Medical College, Datta Meghe Institute of Higher Education and Research, Sawangi (Meghe), Wardha, Maharashtra, India

### **&Corresponding author**

Ashwin Karnan, Department of Respiratory Medicine, Jawaharlal Nehru Medical College, Datta Meghe Institute of Higher Education and Research, Sawangi (Meghe), Wardha, Maharashtra, India

## Image in medicine

A 54-year-old male presented to the outpatient department with complaints of black discoloration of skin and nails for the past 1 month. The patient gave a history of multi-drug resistant sputum positive tuberculosis for which he is on antitubercular drugs (Isoniazid, Ethambutol, Pyrazinamide, Clofazimine, Bedaquiline, Levofloxacin, and Ethionamide) for the past 9 months. A dermoscopy was done which showed yellow globules in a honeycombing pattern and hyperpigmentation with sparing of the sweat glands. A diagnosis of Clofazimine-induced hyperpigmentation was made. As a Physician, with tuberculosis nearing elimination, monitoring and

managing the adverse effects of drugs is important. Clofazimine is a riminophenazine dye that has both anti-microbial and anti-inflammatory action. It is absorbed orally and is known to accumulate in tissues. It has a very long half-life of about 70 days and is excreted in small amounts in

bile, urine, and sweat. It is used in leprosy, multidrug-resistant tuberculosis, lepra reaction, and in other mycobacterial infections. Clofazimine-induced pigmentation is reversible but takes months to years to clear after stopping the drug.



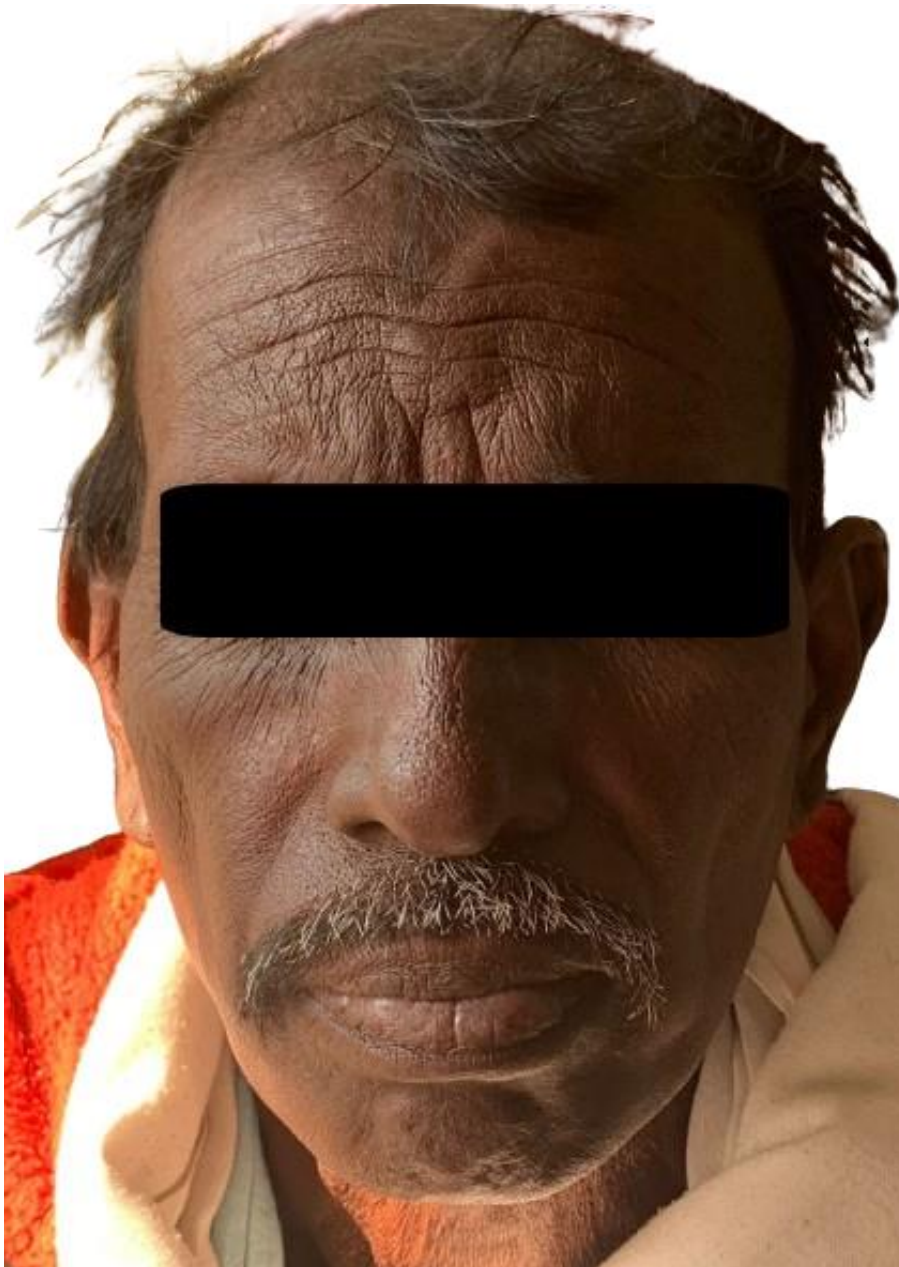

**Figure 1:** the patient showing generalized hyperpigmentation over the face